

## Spot the Diagnosis-1



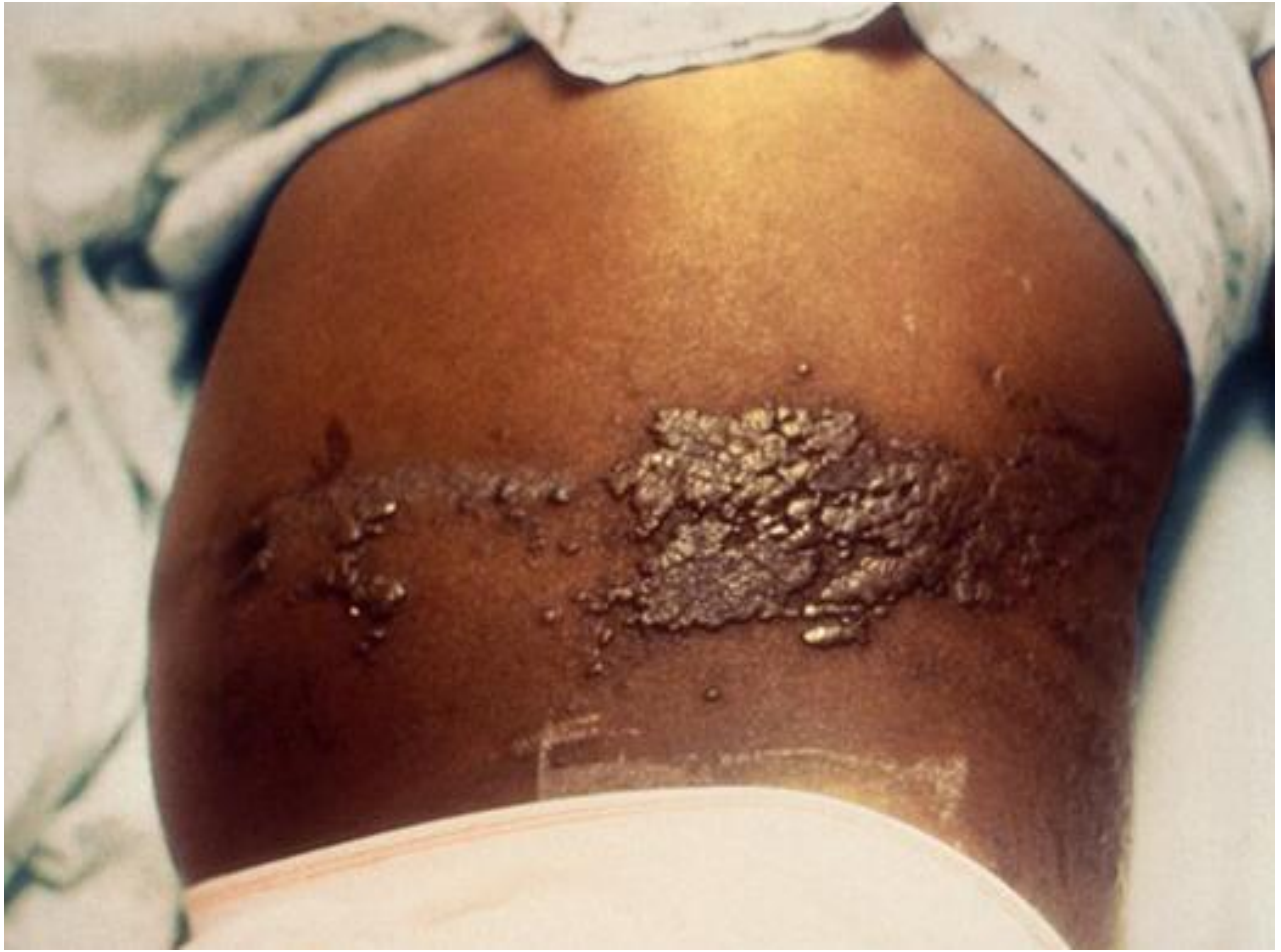

An eight years old male boy, admitted in the hospital, with C/O fever, malaise, rash, itching and pain in Left lumbar region.

(Mail us your answers to <nh\_redhills@yahoo.com>)